Label the human skeleton



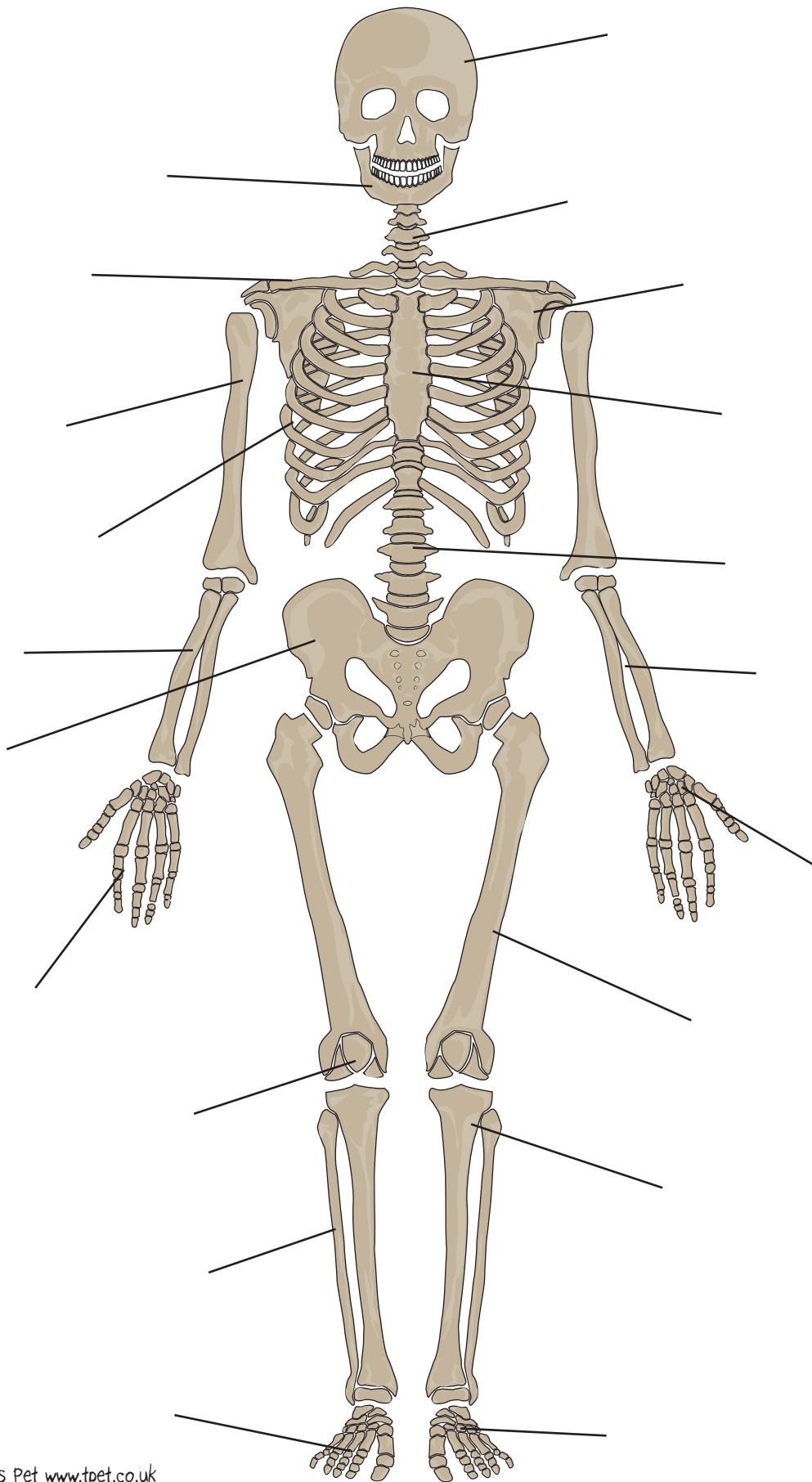

Copyright 2012 Teacher's Pet www.tpet.co.uk

metatarsals

radius

mandible

scapula

neck vertebrae

patella

pelvis

clavicle

sternum

carpals

fibula

phalanges

rib cage

cranium

vertebra

ulna

humerus

tarsals

tibia

femur

Label the human skeleton



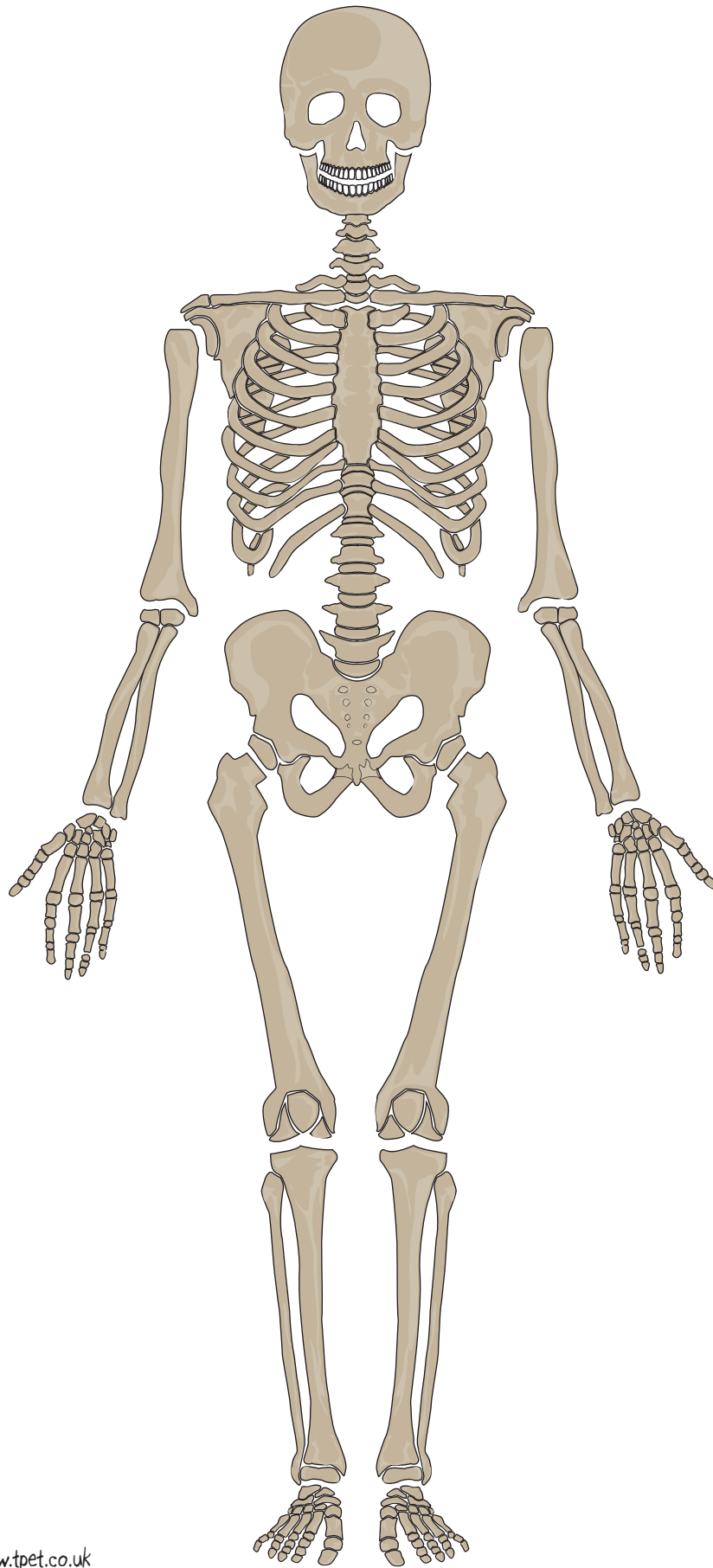

Copyright 2012 Teacher's Pet www.tpet.co.uk

metatarsals

radius

mandible

scapula

neck vertebrae

patella

pelvis

clavicle

sternum

carpals

fibula

phalanges

rib cage

cranium

vertebra

ulna

humerus

tarsals

tibia

femur

Label the human skeleton



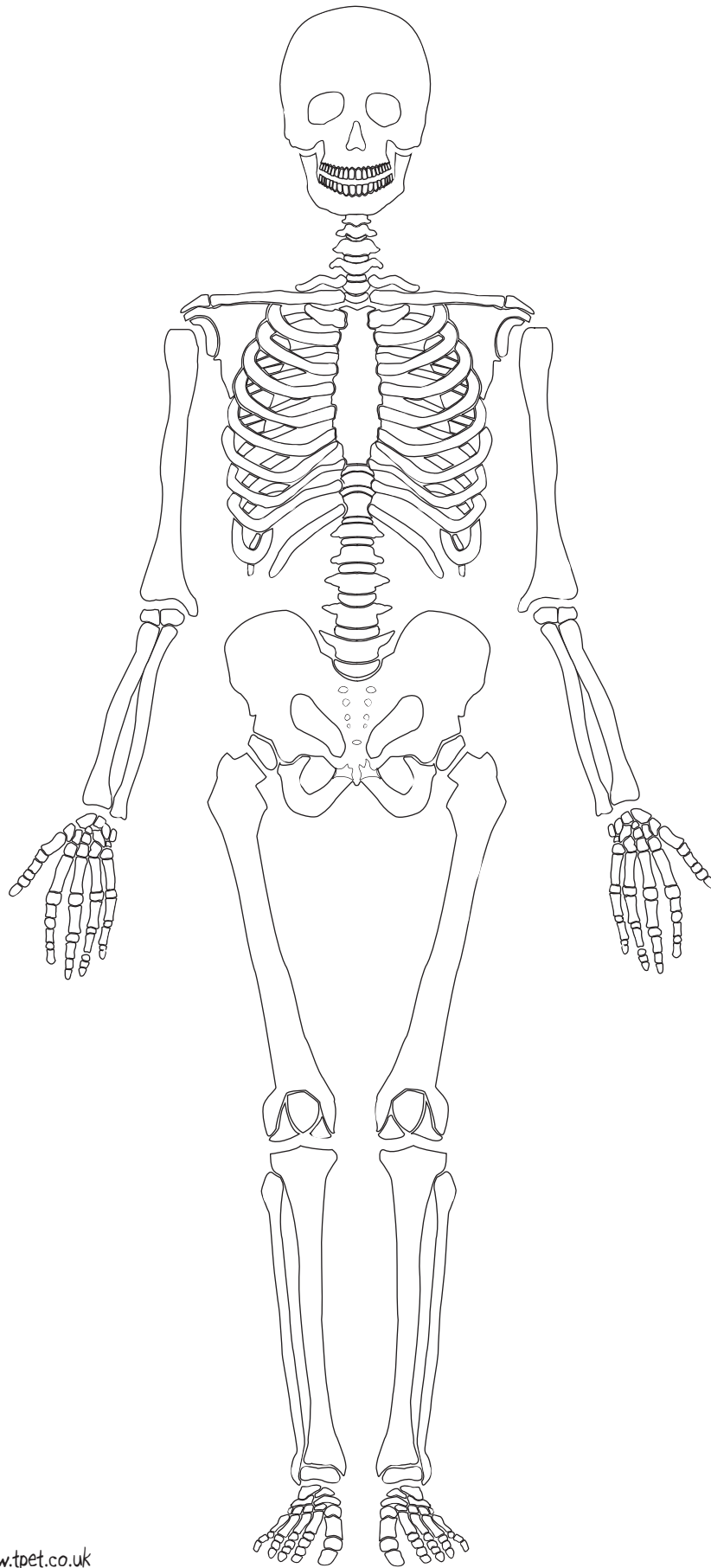

Copyright 2012 Teacher's Pet www.tpet.co.uk

metatarsals

radius

mandible

scapula

neck vertebrae

patella

pelvis

clavicle

sternum

carpals

fibula

phalanges

rib cage

cranium

vertebra

ulna

humerus

tarsals

tibia

femur